SPECIAL CONTRIBUTION

Point-of-care ultrasound in pelvic health: scope of practice, education and governance for physiotherapists

M. J. Smith

College of Biomedical and Life Sciences, Cardiff University, Cardiff, UK

G. M. Donnelly

Private Practice, Maguiresbridge, Enniskillen, County Fermanagh, UK

L. Berry

College of Health, Medicine and Life Sciences, Brunel University, London, UK

S. Innes

School of Sport, Rehabilitation and Exercise Sciences, University of Essex, Colchester, UK

J. Dixon

Montagu House Healthcare, Alnwick, UK

Abstract

Pelvic health and pelvic floor dysfunction have wide-reaching implications across a range of patient groups. Placing ultrasound imaging into the hands of assessing and treating clinicians (i.e. point-of-care ultrasound, PoCUS) can provide a step change in clinical effectiveness and efficiency. Pelvic floor dysfunction is managed by one or more members of a multidisciplinary team that includes physiotherapists. Physiotherapists' involvement includes diagnosis, patient education, identifying shared treatment goals, using rehabilitative strategies and empowering patients through self-management. Drawing upon existing publications in this area and applying framework principles, the authors propose a clinical and sonographic scope of practice for physiotherapists as part of supporting the consolidation and expansion of pelvic health PoCUS. Education and governance considerations are detailed to ensure the robust and safe use of this modality. Alongside empowering the use of ultrasound imaging by clinicians such as physiotherapists in the UK and internationally, we provide clarity to other members of the care pathway and ultrasound imaging professionals.

Keywords: education, governance, pelvic floor, pelvic health, physiotherapy, PoCUS, scope of practice, ultrasound imaging.

Introduction

Pelvic health and pelvic floor dysfunction

The term pelvic health refers to the relationship of the anatomy, physiology and functionality of the lumbopelvic region. Along with musculoskeletal elements, it comprises urological, obstetric, gynaecological and colorectal conditions (Frawley *et al.* 2021). Pelvic floor dysfunction (PFD) may lead to various clinical presentations, including urinary and faecal incontinence,

Correspondence: Mike Smith, College of Biomedical and Life Sciences, Cardiff University, College House, King George V Drive East, Heath Park, Cardiff CF14 4EP, UK (e-mail: smithmj2@cardiff.ac.uk).

emptying disorders of the bladder or bowel, pelvic organ prolapse, sexual dysfunction, and pelvic pain (NICE 2021). Pelvic health issues seen by physiotherapists and the wider multidisciplinary team (MDT) include those associated with pregnancy and childbirth, the menopause, and pelvic cancers. Furthermore, these can span across all life stages and apply regardless of gender.

Care pathway components

Care pathways related to pelvic health (e.g. urogynaecology) typically encompass an MDT approach to management, and may involve

surgery, pharmacology, psychosocial and/or rehabilitation interventions (Jha et al. 2007; NICE 2021). The selection and sequencing of these are highly individualized, and will be informed by the presenting condition, clinician and patient preference, the likelihood of a successful outcome and resource availability.

Physiotherapists are a professional group whose input may occur at various points in a pelvic healthcare pathway (PHCP). Physiotherapy input may be the primary choice for patient management (Nucifora *et al.* 2021); alternatively, it may be complementary to other interventions (NICE 2021). In this regard, physiotherapists play a key role in patient assessment and conservative rehabilitation, as well as supporting the wider MDT by signposting and maximizing the benefit of invasive or surgical interventions.

Point-of-care ultrasound in pelvic health

Ultrasound imaging provides a dynamic, "bedside", non-ionizing tool to image a wide range of tissues and organ systems, including the lumbopelvic region (AIUM & IUGA 2019). While ultrasound imaging would historically be performed by radiologists or career sonographers within an imaging department, the application of this modality by assessing and treating clinicians (i.e. point-of-care ultrasound, PoCUS) is an area of rapid expansion (Cormack et al. 2019). The emphasis here is on combining clinical assessment and ultrasound imaging to help answer a focused clinical question, and/or to facilitate a particular treatment approach (Dietrich et al. 2017; LaCross et al. 2021). It has the potential to play a major role in enhancing PHCPs (LaCross et al. 2021). However, the lack of a clear sonographic framework [regarding scope of practice (ScoP), education and governance] within which this imaging modality is deployed raises potential concerns about safety, litigation, clarity of role and communication across the care pathway.

Current situation for physiotherapists using point-of-care ultrasound in the UK

At the time of writing, there is an absence of guidance regarding the use of PoCUS (including in PHCPs) by physiotherapists in the UK. Ultrasound is a non-regulated imaging modality, and thus, there are no absolute barriers to its use in healthcare settings; this is compounded by the lack of protection for the title of "sonographer" (SCR & BMUS 2019). The professional,

educational and trade union body for physiotherapists in the UK (i.e. the Chartered Society of Physiotherapy, CSP) recently presented their updated "four pillars of physiotherapy practice", which include "diagnostic technologies" (CSP 2020). Chartered Society of Physiotherapy indemnity insurance covers use of this diagnostic imaging modality where physiotherapists' ultrasound imaging ScoP demonstrably aligns with their role as a physiotherapist (see the section on "Governance" below). However, there is no published guidance on the use of ultrasound imaging by physiotherapists in the UK pertaining to what is or is not within ScoP; this includes its use in PHCPs.

Aim of the present paper

The present authors draw upon existing publications in this area, and their collective expertise in ultrasound imaging (i.e. PoCUS and career ultrasound imaging, and education and governance), PFD and the role of physiotherapists in the PHCP. In applying foundation principles (namely, a framework approach to PoCUS developed by the lead author, M.J.S.), this article describes the first attempt to identify, present and align a clinical and sonographic ScoP for physiotherapists working in PHCPs, along with education and governance considerations. The aim is to provide guidance to pelvic health physiotherapists in the UK and their managers who want to incorporate ultrasound imaging into their clinical practice. For similar professional groups working in PHCPs, as well as for pelvic health physiotherapists outside of the UK, it provides a framework for integrating ultrasound imaging into their clinical practice. In parallel, it provides clarity regarding the use of ultrasound imaging to other members of the care pathway (e.g. treating clinicians such as gynaecologists, urologists, colorectal surgeons and nurses), and imaging professionals such as radiologists, sonographers and sonographer-midwives.

Pelvic-health-related clinical presentations, including the role of point-of-care ultrasound

To contextualize the use of PoCUS by physiotherapists in PHCPs, Table 1 draws upon previous publications in the area (Haylen *et al.* 2010; Bø *et al.* 2017; Carrington *et al.* 2018; AIUM & IUGA 2019; Frawley *et al.* 2021; LaCross *et al.* 2021) to present a range of pelvic-health-related

Table 1. Aims and role of physiotherapy for pelvic health clinical presentations, including the role of point-of-care ultrasound, grouped according to (a) assessment and diagnosis, (b) treatment, and (c) integration with the wider multidisciplinary team (potential role for ultrasound imaging in bold): (MDT) multidisciplinary team

Clinical presentation	Aims and role of physiotherapy
Urinary incontinence (stress/urge/mixed/overflow*)	 (a) Differentiate actual or likely cause(s) of urinary incontinence (including psychological, anatomical/structural, muscle weakness, neurological impairment etc.) as a foundation for subsequent management† (b) Informed by the above, treatment approaches include education, behavioural strategies, pelvic floor motor relearning and urethral support devices (c) Communication of findings/management approach to referring clinician and/or other care pathway members; where appropriate, liaison with other MDT members for investigations, red flags, surgical intervention, etc.
Pelvic organ prolapse	 (a) Differentiate the presence and severity of pelvic organ prolapse†‡ (b) Informed by the above, treatment approaches include education, pelvic floor motor relearning and strengthening, pessary intervention, and voiding and defecation techniques (c) Communication of findings/management approach to referring clinician and/or other care pathway members; where appropriate, liaison with other MDT members for investigations, red flags, surgical intervention, etc.
Faecal incontinence/obstructive defecation/constipation/obstetric anal sphincter injuries	 (a) Differentiate the actual or likely cause(s) of presenting symptoms (including psychological, anatomical/structural, muscle weakness, neurological impairment dietary influence, side effect of medications, etc.) as a foundation for subsequent management; visualization of anal sphincter complex, and evaluation of motor control, recruitment quality, and coordination and endurance of the sphincter and greater pelvic floor complex (b) Informed by the above, treatment approaches include education, behavioural strategies, pelvic floor and sphincter motor relearning, biofeedback, and
Pelvic pain syndromes	defecation dynamics (c) Communication of findings/management approach to referring clinician and/or other care pathway members; where appropriate, liaison with other MDT members for investigations, red flags, surgical intervention, etc. (a) Differentiate the actual or likely cause(s) of pain (including psychological, anatomical/structural, neurological, etc.) as a foundation for subsequent management (b) Informed by the above, treatment approaches include education, behavioural
Recurrent urinary tract infections	strategies and pelvic floor motor relearning, including down-training, biofeedback, etc. (c) Communication of findings/management approach to referring clinician and/or other care pathway members; where appropriate, liaison with other MDT members for investigations, red flags, surgical intervention, etc. (a) Differentiate actual or likely cause(s) of recurrent urinary tract infections (including anatomical/structural, urinary retention, dietary influence, bladder
Diastasis rectus abdominis	hygiene, etc.) as a foundation for subsequent management (b) Informed by the above, treatment approaches include education, behavioural strategies, pelvic floor motor relearning, voiding techniques, bladder training and hygiene, defecation dynamics, etc. (c) Communication of findings/management approach to referring clinician and/or other care pathway members; where appropriate, liaison with other MDT members for investigations, red flags, surgical intervention, etc. (a) Differentiate the presence and severity of diastasis rectus abdominis by measuring the inter-recti distance at rest and during dynamic tests†
	(b) Informed by the above, treatment approaches include education, abdominal motor relearning and strengthening, and intra-abdominal pressure strategies† (c) Communication of findings/management approach to referring clinician and/or other care pathway members; where appropriate, liaison with other MDT members for investigations, red flags, surgical intervention, etc.

clinical presentations that have been grouped together (in column 1) from a physiotherapy perspective according to commonalities of pathophysiology, anatomy or manifestation. Column 2 summarizes the aims and roles of physiotherapy in each of these clinical presentations, and in so doing, provides a synopsis of the pelvic health physiotherapy specialty in the UK. Reflecting the breadth of physiotherapists' roles and activities, these are grouped according to: (1) assessment and diagnosis; (2) treatment; and (3) integration with the wider MDT.

[†]Comparative evaluation in various positions (e.g. lying and standing).

[‡]Identification of the uterus, bladder, urethra and rectum, including the anatomical relationship compared to the expected norm.

The use of bold text highlights where PoCUS imaging can complement or make those elements possible (AIUM & IUGA 2019; LaCross *et al.* 2021), and this includes where the modality may contribute to the physiotherapist's differential assessment, application of therapeutic intervention and patient education processes for a range of presentations.

It is noted that other conditions that relate to the pelvic region, but are not explicitly mentioned in column 1, may be of relevance. Examples such as pelvic cancers and complications of their subsequent treatment can fall within clinical presentations such as urinary incontinence and pelvic pain syndromes. Similarly, sexual dysfunction may be associated with or consequent to clinical presentations such as pelvic pain syndromes. Aligning with Table 1, Table 2 presents some key advantages conferred by the use of PoCUS by physiotherapists in PHCPs (Brækken et al. 2010; Stafford et al. 2015; Lone et al. 2016; Carrington et al. 2018; AIUM & IUGA 2019; Frawley et al. 2021; LaCross et al. 2021; Mastwyk et al. 2021).

A framework approach to supporting pointof-care ultrasound

Ultrasound imaging can be theorized to have the potential to transform the clinical effectiveness and efficiency of patient management (including by physiotherapists) in PHCPs (Dietz 2017). However, ultrasound imaging of the pelvic region can encompass a wide range of potential tissue types, organ systems, gestational processes, clinical differentials and disease processes (Dietz 2017). Furthermore, there is potential for overlap with a number of other professionals who may use ultrasound imaging in this region; for example, radiologists, career sonographers, midwife sonographers, obstetricians and gynaecologists.

To provide a robust foundation for the use of PoCUS by physiotherapists in PHCPs – and provide clarity to other members of the care pathway (including those who use ultrasound imaging) – the authors present a framework for PoCUS (Fig. 1). This comprises the elements of (1) ScoP, (2) education and competency, and (3) governance; definitions of these terms are provided in Table 3. These terms are well established in the published literature, having been described by authors such as Ambasta *et al.* (2019), LoPresti *et al.* (2019), Lee & DeCara (2020) and Teunissen *et al.* (2021). The PoCUS framework approach was devised by the lead author (M.J.S.) (stemming from

longstanding work across a range of sonography and PoCUS specialities in the domains of education, workforce planning, policy and legislation) in response to a perceived need to provide comprehensive and integrated solutions for its integration into healthcare systems. The concept is that each of the elements inform and must be in alignment with each other for robust delivery of PoCUS, including areas of activity such as PoCUS by physiotherapists in PHCPs. The application of the framework to pelvic health evolved through the collation of expert opinion via informal focus group activity, and alignment with contemporary literature. At the time of writing, the PoCUS framework approach is being applied in a range of other areas of clinical practice; as such, the present paper shares some generic content with Smith et al. (2022).

A framework for point-of-care ultrasound by physiotherapists in pelvic healthcare pathways

Scope of practice

Noting the definitions provided in Table 3, the content (in bold) in Table 1 outlines the potential breadth of the ScoP for PoCUS by physiotherapists in PHCPs. In this regard, a "rule in" approach is emphasized, whereby clinical assessment and reasoning formulate *a priori* the likely differentials – which ultrasound imaging is then used to identify (as appropriate) (Shokoohi *et al.* 2020). This is in contrast to a "rule out" approach (more typically employed by services provided by imaging professionals such as radiologists and sonographers), where a range of potential sonographic findings (and subsequent clinical differentials) may be ruled out via the imaging (Shokoohi *et al.* 2020).

As noted in Table 4, defining the ScoP provides clarity, and thus, confers a range of benefits for various key stakeholders. As part of this, clarification regarding the ultrasound imaging *not* performed and/or the interpretation/reporting *not* undertaken from that ultrasound imaging and/or the clinical decision-making *not* informed by that ultrasound imaging is of equal relevance. Examples of these include:

- gestational status or foetal imaging, which includes, for example, confirmation or exclusion of current pregnancy (including ectopic pregnancy) and foetal assessment;
- prostate pathology (e.g. differentiation of benign prostatic hyperplasia from metastatic disease); and

Table 2. Advantages conferred by the use of point-of-care ultrasound (PoCUS) by physiotherapists in pelvic healthcare pathways (PHCPs): (MDT) multidisciplinary team; and (sEMG) surface electromyography

surtace electromyography		
Advantages of PoCUS	Rationale	Comparator/traditional approach
Improved access to care for certain PHCP patient groups* Improved clinical validity for assessment	Non-invasive approach (i.e. PoCUS) can be well tolerated; therefore, removes barrier to accessing high-quality care PoCUS allows direct visualization (and differentiation) of relevant structures (as per Table 1) PoCUS can be performed in functional positions such as standing	Invasive procedures (e.g. digital examination or internal sEMG), which may be inappropriate or poorly tolerated Digital examination of the pelvic floor or internal sEMG, but there are concerns regarding reproducibility with digital examination; sEMG suffers from cross-talk as a confounder for differentiating individual muscle recruitment
Improved patient education and understanding of their presentation (overlaps with next row)	Personalized education that is supported by real-time images and explanation (linked to the individual's symptoms) can facilitate improved health literacy, and potentially, improved compliance with management	Explanation assisted by models, diagrams, leaflets, etc.
Improved clinical validity for biofeedback	Allows patient to directly visualize relevant structures during pelvic floor motor relearning, etc. (as per Table 1)	Digital examination of the pelvic floor or internal sEMG
Enhanced treatment efficacy	PoCUS as a repeatable, objective measure to support traditional approach to clinical diagnosis; this enhances the accuracy and rationale of the clinical diagnosis reached, optimizing the formulation of subsequent treatment	Clinical diagnosis based upon history taking, digital examination and sEMG
Enhanced integration with the wider MDT	Aligning PoCUS with MDT crossover of roles enables a common approach to terminology, and a better approach to communicating and understanding respective roles	Largely physiotherapy-specific terminology and findings
Staff development and teaching	Visual biofeedback offered by PoCUS enables physiotherapists to develop knowledge and skills in PHCPs as part of a wider understanding of the assessment and management of patients	Shadowing clinics involving traditional approaches described above

*Includes paediatric patients, vulnerable adults (e.g. those with an intellectual disability), patients with pelvic pain, etc.

Table 3. Definitions of scope of practice, education and competency, and governance: (UI) ultrasound imaging

Term	Key elements	Additional information
Scope of practice	Refers to the context and scope of the UI performed, <i>plus</i> the interpretation/reporting of that UI, <i>plus</i> the clinical decision-making informed by that UI	Scope of practice allows for specifying any UI that is <i>not</i> going to be performed, and/or where UI is performed, any interpretation/reporting <i>not</i> undertaken, and/or where UI is performed, any clinical decision-making <i>not</i> informed by the UI
Education and competency	Refers to education undertaken (both informally and formally), and subsequent assessments of competency	Transparent, purposeful and efficient education provision and competency assessments are made possible by aligning with the scope of practice Appropriate education and competency are key contributors to safety and governance
Governance	Includes legal and professional permissions (professional <i>and</i> regulatory body – if different), insurance arrangements, and quality assurance	These are in part informed by scope of practice, professional and local/national agreements, and care pathway arrangements

Table 4. Governance and care pathway benefits of describing scope of sonographic and clinical practice

Audience	Utility of defining the scope of practice (clinical and sonographic)
Referring clinician and other members of the care pathway (e.g. gynaecologist and urologist)	The referring clinician is aware of what the physiotherapist has the remit to scan, and what can be inferred from the scan; just as importantly, they are aware of the limitations of the scan, and that, for aspects that are outside the scope of practice (e.g. imaging for or identification of a space-occupying lesion, and ectopic pregnancy), the scan is not for the purposes of either confirming or excluding
Patient	In providing informed consent, the patient is aware of what the imaging is being performed for, but just as importantly, what the imaging is not being performed for (as above)
Professional body and regulatory body	The professional and regulatory bodies can identify that the imaging being performed and the clinical inferences derived from the scan are permissible for that clinician/profession, and correspondingly, can confer permission to proceed/professional indemnity coverage
Insurer (professional body, employer or third party)	The insurer can consider the scope of sonographic and clinical practice to determine whether insurance coverage can be provided, and to more accurately determine any insurance premium
Manager of the clinician	The manager provides clarity regarding what the clinician will be imaging, and what they will be doing with that information; as such, this allows for the design and staffing of existing and new care pathways
Education provider	The education provider provides clarity regarding the requisite education content, and the necessary areas for evidencing competency; this includes the clinical indication for and the clinical implementation of the sonographic information
Clinician	The clinician can undertake the necessary education and competency assessment requirements, and can be confident that the relevant governance elements have been addressed and that clinicians upstream/downstream are aware of the remit of the scan

• primary identification of fibroids, cysts or gynaecological tumours.

While the above lie outside a physiotherapist's ScoP, these may be identified as either incidental or concurrent imaging findings. Just as a physiotherapist has a duty of care to escalate any suspicion of red flag signs when assessing patients in the absence of ultrasound imaging, it is also necessary that they can act upon any imaging concerns (SCR & BMUS 2019). In this regard, a clear protocol must be in place for the clinician to be able to discuss concerns, and for the clinical assessment and/or imaging of the patient to

be escalated. This could potentially include options for direct communication with those who have access to more-specialist ultrasound imaging expertise, other imaging modalities, and/or surgical or medical opinion. This highlights the importance of physiotherapists who use PoCUS in PHCPs undertaking their ultrasound imaging as part of a wider clinical and imaging team.

Education and competency

As per Figure 1 and Table 3, the education and competency elements must align with and should be reflective of the ScoP. Consideration of how the clinical-physiotherapy elements of

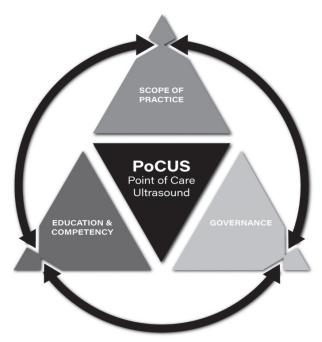

Figure 1. A framework for point-of-care ultrasound. Concept by Dr Mike Smith; image created by Dan Molloy (freshwater.media). © Copyright 2021 Dr Mike Smith.

Table 1 can be learnt and competency evidenced are beyond the scope of the present paper, but would include both informal training and formal courses, mentoring and feedback regarding pathology, clinical reasoning, and clinical management (Frawley *et al.* 2019).

In terms of ultrasound-imaging-specific education and competency, Table 5 provides a summary of key considerations regarding postregistration education and competency; this aligns with performance, interpretation and reporting on ultrasound examinations (National Occupational Standard) (SfH 2019). When combined with Table 1, these essentially provide a template for a potential "PoCUS by physiotherapists in PHCPs" curriculum. Looking forwards, the present authors advocate that educators map to these in creating the next generation of courses by which physiotherapists using PoCUS in PHCPs can robustly and comprehensively undertake their requisite learning, and demonstrate initial competency.

In the same manner, if an individual were to undertake a pre-existing course (e.g. via the International Society of Ultrasound in Obstetrics and Gynecology, short courses by recognized clinicians skilled in pelvic health ultrasound imaging), then mapping across to the content in Tables 1 and 5 would provide a foundation for determining whether the requisite education and competency components are addressed.

Regardless of the course type, key considerations for course providers, individual learners and their managers include: whether the full range of foundation and speciality-specific elements are taught and assessed; whether the course has been externally scrutinized by a body such as the Consortium for the Accreditation of Sonographic Education (CASE); and the importance of demonstrable competency via a formal assessment route in terms of any subsequent need to defend the clinical practice of an individual (CASE 2020). As emphasized in Table 5, the availability of suitably qualified and experienced mentor(s), and access to an appropriate patient mix for directly supervised scanning are crucial components of PoCUS training. However, these are also widely acknowledged as bottlenecks in PoCUS training (Whittaker et al. 2019), and this is likely to be particularly acute where a specialism is developing PoCUS capacity. Mechanisms to potentially address this include accessing mentorship and observed practice at another unit or trust – or via other professionals, such as midwife sonographers, who may have overlapping areas of PoCUS practice. Key considerations here include: the time burden involved in observing and being observed; honorary contracts; and possible reciprocal working arrangements.

It is acknowledged that courses that meet the above considerations, and that are specifically tailored to physiotherapists using PoCUS in PHCPs, are not – at the time of writing – available in the UK. In the short term, a pragmatic approach could include the following:

- For an individual physiotherapist or a service that currently provides PoCUS in PHCP:
 - consider whether they have undertaken the relevant foundation educational elements (rows 1-3 of column 1 in Table 5);
 - o identify the relevant elements(s) of ScoP (in Table 1) that they currently provide, and consider whether they have undertaken the relevant educational elements (rows 4 and 5 of column 1 in Table 5);
 - where the above identify any shortcomings, then the individual physiotherapist or service should consider either (1) undertaking learning in the requisite areas (this could be self-directed, short-course provision or existing courses in PHCP ultrasound imaging by other professionals, such as midwives and obstetric/gynaecology sonographers), or (2) amending their current ScoP to align with those areas where there are no short-comings; and

27

.,	i examination
	ca
-	CER
L	structured
	e S
	ecn
-	00
(1000	CNCE)
	·
	oetenc/
	i comi
	an T
	<u></u>
	cat
	z educat
	=
	=
	s regardi
	s regardi
	considerations regardi
	considerations regardi
	5. Key considerations regardi
1	le 3. Key considerations regardi
1	5. Key considerations regardi

0		
Educational elements	Potential educational mechanisms and assessment of competency	Relevance to scope of practice
 (1) Critical understanding of how an ultrasound image is generated; includes: fundamental physics, as applied to ultrasound artefacts and how to manage/interpret these (2) Image optimization; includes: the function of ultrasound machine settings (relating back to fundamental physics principles) "knobology" and application of image optimization strategies in practical scenarios (3) Safety and professional considerations; includes: thermal and non-thermal effects, and ALARA [as low as reasonably achievable] principles infection prevention and control use of evidence-based protocols, and taking and labelling of standardized views reporting terminology secure storage of images and their integration into the electronic patient record of the wider care pathway awareness of the benefits and limitations of ultrasound imaging, and the role of other imaging modalities indications for performing a scan (includes informed patient content) 	Face-to-face teaching and/or provision of online/pre-reading material Multiple choice questions/coursework around imaging scenario(s) Include provision of online/pre-reading material; however, hands-on teaching is essential (e.g. using phantoms, simulators and healthy subjects) Overlap with I; however, hands-on assessment is essential, and could be integrated with an OSCE format Include provision of online/pre-reading material, although practical teaching is essential Overlap with I and 2; hands-on assessment is essential, and could be integrated with an OSCE format	As core underpinning principles, PoCUS users require an awareness of the limitations of the modality, and how to interpret the sonographic representation of tissues. Image optimization techniques are essential for high-quality imaging practice, and allow for adaptation to different ultrasound machines and clinical scenarios safety considerations that are generic in ultrasound imaging and specific to pelvic region scanning Standardized image-taking, recording and reporting allow for consistency with other ultrasound imagers As professionals without a pre-existing foundation in imaging, awareness of the indications for, and the role of, other imaging modalities is essential
(4) Imaging of "hormal" anatomy; includes: ability to use standardized protocols, recognize normal anatomical variation, and adapt imaging based on factors such as high levels of adipose tissue, poor patient positioning or poorly imaging tissues (5) Imaging of "non-normal" anatomy; includes: awareness of the range of sonographic presentations associated with different pathologies/clinical scenarios; where applicable, how to perform a differential sonographic diagnosis how to adapt imaging based on factors such as high body mass index, poor patient positioning or poorly imaging tissues clinical relevance (or otherwise) of sonographic findings, including false positives/negatives	Include provision of online/pre-reading material; however, hands-on teaching is essential (e.g. using simulators, and more importantly, healthy subjects); requires a range of "normal" presentations Overlap with I and 2; however, hands-on assessment is essential and could be integrated with an OSCE format Include provision of online/pre-reading material; however, hands-on teaching is essential (e.g. using simulators, and more importantly, patients); requires a range of different pathologies/clinical presentations Essential requirements include availability of a suitably qualified and experienced mentor, access to an appropriate patient mix, and directly supervised scanning Overlap with I and 2; however, hands-on assessment is essential; directly supervised assessment of scanning patients is the recommended approach, along with logbook of scans undertaken and critical reflection upon subsequent clinical decision-making	Awareness of the range of "normal" presentations provides a reference for identifying deviations from normal Provides an opportunity to familiarize oneself with strategies for addressing suboptimal imaging prior to moving onto imaging "non-normal" presentations Awareness of the range of pathological/clinical presentations, including the spectrum of severity Ability to adapt imaging practice to address suboptimal imaging practice to address suboptimal imaging practice to address ha awareness of how to interpret the imaging findings, implement these into clinical decision-making/treatment and communicate these to the other care pathway members (as appropriate)

- o for aspects where no formal assessment of competency has previously been undertaken, consider options such as (1) undertaking and documenting formal reviews of technique, image generation and interpretation with a suitably experienced professional, and (2) embedding ongoing quality assurance mechanisms, such as audit and double-scanning lists.
- For an individual physiotherapist or a service that is looking to provide PoCUS in PHCP:
 - o use a combination of the educational elements (rows 1–5 of column 1 in Table 5) and the relevant elements(s) of ScoP (Table 1) that they intend to provide;
 - consider current educational opportunities (e.g. short-course provision or existing courses in PHCP ultrasound imaging by other professionals), and map these against the educational elements and ScoP identified above;
 - the above should allow for pragmatic assessment of educational requirements, and where possible, these should include formal assessments of competency; and
 - if not possible, consider the mechanisms mentioned above.

Because of the necessity for high-level clinical reasoning skills (which are required to appropriately choose to use ultrasound imaging and to integrate those findings into patient management), a physiotherapist using PoCUS in a PHCP requires a substantial level of PHCP clinical skills and experience. As such, training in PoCUS should occur at the postgraduate level, and be provided by someone with the appropriate level of experience in PHCP care that is relevant to their subsequent PoCUS in PHCP ScoP.

Governance

The use of a medical imaging modality by clinicians without a background in career imaging inevitably raises governance questions. For physiotherapists in the UK who are members of the CSP (with the relevant level of CSP-provided indemnity insurance), then the key consideration is that the scope of practice must demonstrably align with their role as a physiotherapist (CSP 2016). In addition, they must be able to show that they are appropriately trained, and have been deemed competent to perform that activity. As such, the ScoP outlined in Table 1 aligns with the role of a physiotherapist working in a PHCP. Combined with the above education and competency considerations, these provide the

foundation for physiotherapists to use PoCUS in PHCPs in a robust manner.

It should be noted that, if a physiotherapist were to use ultrasound imaging in a manner that is demonstrably outside of his or her ScoP (e.g. akin to that of a career sonographer or midwife sonographer), then the above would not apply. Instead, they would need to ensure vicarious liability coverage via their employer, or suitable insurance coverage if working privately. Caveats around appropriate training and demonstrable competency for such roles would apply.

As noted in Table 4, clarity regarding the current ScoP for a physiotherapist using PoCUS in a PHCP facilitates awareness by other care pathway members of what the scan is and is not undertaken for, and also supports clinical managers in care pathway design and staffing. The use of terminology to explicitly clarify the nature of the scan is encouraged. An example of the professional context to the imaging process that could be communicated to colleagues is:

"Aligning with the scope of clinical and sonographic practice outlined for physiotherapists working in [PHCPs] using [PoCUS] in the UK (Smith *et al.* 2022), this ultrasound scan is undertaken for the purposes of assessing pelvic floor function and pelvic organ support as an adjunct to pelvic physiotherapy management. The identification of other anatomical or pathological elements is explicitly beyond the scope of practice of the clinician. Therefore, the scan cannot be relied upon to either confirm or exclude any such anatomical, gestational or pathological elements."

Quality assurance considerations include data protection, storage of images, continuing professional development (CPD) and access to a second opinion (Cormack et al. 2019). As PoCUS is often undertaken in non-radiology settings, direct access to a picture archiving and communication system (PACS) for secure storage and backing up of sonographic images may not be available. This poses a risk to data security, as well as continuity of care and the ability to review image quality. Mechanisms for the secure storage of sonographic images will need to be addressed, and these may include bespoke mechanisms to upload to a PACS, the use of secure cloud storage (or the use of other secure image storage capacity, as advised by a data compliance officer) and reporting systems that can integrate with pre-existing patient record systems.

As part of best practice, physiotherapists using PoCUS in PHCPs should undertake an ongoing audit of their practice. Double-scanning with an experienced colleague and discussion of complex cases with a more-experienced imager should also be undertaken as part of CPD and quality assurance activities (Caserta *et al.* 2020).

Broader considerations

Expansion of scope of practice

The description of a clinical and sonographic ScoP is not intended to stifle innovation, or the development of physiotherapy clinical practice or roles in PHCPs. The inclusion of both observational/feedback and differential diagnostic roles (AIUM & IUGA 2019) within the ScoP presented in Table 1 is intentional. It reflects both the high-level skills and autonomy of physiotherapists using PoCUS in PHCPs, and the transformative impact of equipping physiotherapists in PHCPs with this imaging modality.

In terms of the future expansion of ScoP, this could include aspects such as the evaluation of levator ani avulsion injury, endoanal ultrasound imaging and intravaginal scanning (Santoro et al. 2016; Carrington et al. 2018), and similarly, the use of less commonly used ultrasound imaging techniques, such as shear wave elastography (Aljuraifani et al. 2018). Applying the principles outlined in the present paper means that, where the activity demonstrably sits within the physiotherapy management of a patient, then professional regulation and CSP insurance considerations would conceivably have already been addressed. Following on from this, education and demonstrable competency considerations would need to be satisfied along with agreement with clinical managers - at which point, such a role could be undertaken.

Research

Evidence relating to the ability of ultrasound imaging to identify different tissues and disease processes can be drawn from a range of PoCUS and traditional ultrasound imaging (e.g. radiology and career sonography) sources. Nonetheless, it is essential to add to the evidence base relating to if, where and how PoCUS can enhance the clinical effectiveness and efficiency of healthcare components and pathways. This includes consideration of optimal education and service delivery models, as well as whether the use of imaging may have a negative impact on clinical outcomes or efficiency of resource use.

The patient experience of being scanned by a physiotherapist (and as part of an assessment/ treatment episode) is also an important area to research.

In relation to physiotherapists using PoCUS in PHCPs, then evidence can be drawn from other professional groups such as gynaecologists, urologists and those involved in sports medicine. Nonetheless, the specifics of how physiotherapists in PHCPs work need to be reflected. The degree of overlap for aspects of clinical practice for advanced pelvic health practitioners and other PHCP MDT members (e.g. continence nurses, gynaecologists and urologists) provides a potential opportunity for pooled research and interprofessional collaboration.

Alignment with the advanced practice agenda

As a progressive area of highly skilled practice, physiotherapists using PoCUS in PHCPs would seem to align naturally with the advanced practice agenda (HEE 2017). However, the present authors advocate that PoCUS in PHCPs has the potential to become a routine part of care pathway physiotherapy practice, and that, as such, these clinicians do not need to be operating at an "advanced level" or above. Nonetheless, the four pillars of advanced practice (clinical practice, leadership and management, education, and research) overlap substantially with the expanding role that is the use of PoCUS in PHCPs by physiotherapists. As such, we encourage PoCUS in PHCP adopters to explore how use of the imaging modality can further advance clinical practice and consultant roles.

A way forward for the use of point-of-care ultrasound by physiotherapists in pelvic healthcare pathways

The present article outlines the authors' proposals for the use of PoCUS by physiotherapists in PHCPs. To further progress this area of clinical and sonographic practice, the opinion of national (e.g. the Pelvic, Obstetric and Gynaecological Physiotherapy professional network of the CSP) and international societies (e.g. the International Urogynecological Association) should be sought. This should include where further refinements, amendments, omissions or additions to the ScoP (Table 1) are warranted, including where different professional or regulatory restrictions in other settings may apply. This process should be undertaken in parallel to consultation with government and/or licensing bodies so that governance implications (see Fig. 1 and Table 3) are

aligned with each other and/or can be updated. In the same way, it is essential to ensure that guidelines and processes fit with individual organizations' local policies regarding aspects such as infection control and documentation.

A direction of travel for other specialities and geographical regions

The present article specifically reflects the situation for physiotherapists in the UK, and in this regard, it is noted that the level of autonomy enjoyed is greater than that of some professionals (i.e. physiotherapists/physical therapists) in some other countries. Therefore, it is hoped that the generic mechanisms outlined in this article will provide a potential road map for such professions and regions to advance their use of ultrasound imaging in a robust and sustainable manner.

Conclusion

Reflecting the potentially transformative role of PoCUS in PCHPs, the present article has presented a combined clinical and sonographic ScoP for physiotherapists in the UK. Using a framework approach, this has been informed by and aligned with education and competency, and governance considerations to provide a robust foundation for PoCUS to support the clinical management of patients with urogynaecological dysfunction and PFD. The mechanisms outlined are applicable to other members of the PCHP as well as physiotherapists outside of the UK.

Acknowledgements

The authors gratefully acknowledge the input of: the CSP (specifically Gill Rawlinson and Pip White) on profession-specific aspects of the work; Dr Heather Venables (CASE) and Gill Harrison (Society and College of Radiographers) for input relating to the wider career ultrasound imaging context of the work; and members of the committee of the Electrophysical Agents and Diagnostic Ultrasound professional network of the CSP for their involvement with precursor work to the pelvic floor ultrasound framework.

Each authors' contribution to the manuscript:

- M. J. Smith conceived framework approach and manuscript writing;
- G. M. Donnelly manuscript writing;
- L. Berry manuscript writing;
- S. Innes manuscript writing; and
- J. Dixon manuscript writing and initiated this area of work.

Declarations

Funding

This work was unfunded

Conflicts of interest

None.

Open access

This article is licensed under a Creative Commons Attribution 4.0 International License, which permits use, sharing, adaptation, distribution and reproduction in any medium or format, as long as you give appropriate credit to the original author(s) and the source, provide a link to the Creative Commons licence, and indicate if changes were made. The images or other third-party material in this article are included in the article's Creative Commons licence, unless indicated otherwise in a credit line to the material. If material is not included in the article's Creative Commons licence, and your intended use is not permitted by statutory regulation or exceeds the permitted use, you will need to obtain permission directly from the copyright holder. To view a copy of this licence, visit: http://creativecommons.org/licenses/by/4.0/

References

Aljuraifani R., Stafford R. E., Hug F. & Hodges P. W. (2018) Female striated urogenital sphincter contraction measured by shear wave elastography during pelvic floor muscle activation: proof of concept and validation. *Neurourology and Urodynamics* 37 (1), 206–212.

Ambasta A., Balan M., Mayette M., *et al.* (2019) Education indicators for internal medicine point-of-care ultrasound: a consensus report from the Canadian Internal Medicine Ultrasound (CIMUS) Group. *Journal of General Internal Medicine* **34** (10), 2123–2129.

American Institute of Ultrasound in Medicine (AIUM) & International Urogynecological Association (IUGA) (2019) AIUM/IUGA practice parameter for the performance of urogynecological ultrasound examinations: developed in collaboration with the ACR, the AUGS, the AUA, and the SRU. *Journal of Ultrasound in Medicine* **38** (4), 851–864.

Bø K., Frawley H. C., Haylen B. T., et al. (2017) An International Urogynecological Association (IUGA)/ International Continence Society (ICS) joint report on the terminology for the conservative and nonpharmacological management of female pelvic floor dysfunction. *International Urogynecology Journal* 28 (2), 191–213.

Brækken I. H., Majida M., Engh M. E. & Bø K. (2010) Morphological changes after pelvic floor muscle training measured by 3-dimensional ultrasonography: a randomized controlled trial. *Obstetrics and Gynecology* **115** (2, Pt 1), 317–324.

Carrington E. V., Scott S. M., Bharucha A., et al. (2018) Advances in the evaluation of anorectal function. *Nature*

- Reviews Gastroenterology and Hepatology 15 (5), 309–323.
- Caserta M. P., Bonnett S. L., La Valley M. C., De Meo S. & Bowman A. W. (2020) Ultrasound practice redesign to improve image quality: implementation of a quality control sonographer. *Journal of the American College of Radiology* 17 (12), 1644–1652.
- Chartered Society of Physiotherapy (CSP) (2016) Scope of Practice. [WWW document.] URL https://www.csp.org.uk/professional-clinical/professional-guidance/scope-practice
- Chartered Society of Physiotherapy (CSP) (2020) Terminology of "Four Pillars" Is Updated. [WWW document.] URL https://www.csp.org.uk/news/2020-12-02-terminology-four-pillars-updated
- Consortium for the Accreditation of Sonographic Education (CASE) (2020) CASE Validation and Accreditation Handbook. [WWW document.] URL http://www.case-uk.org/handbook
- Cormack C. J., Wald A. M., Coombs P. R., Kallos L. & Blecher G. E. (2019) Time to establish pillars in pointof-care ultrasound. *Australasian Journal of Ultrasound* in Medicine 22 (1), 12–14.
- Dietrich C. F., Goudie A., Chiorean L., *et al.* (2017) Point of care ultrasound: a WFUMB position paper. *Ultrasound in Medicine and Biology* **43** (1), 49–58.
- Dietz H. P. (2017) Pelvic floor ultrasound: a review. Clinical Obstetrics and Gynecology **60** (1), 58–81.
- Frawley H. C., Neumann P. & Delany C. (2019) An argument for competency-based training in pelvic floor physiotherapy practice. *Physiotherapy Theory and Practice* **35** (12), 1117–1130.
- Frawley H., Shelly B., Morin M., *et al.* (2021) An International Continence Society (ICS) report on the terminology for pelvic floor muscle assessment. *Neurourology and Urodynamics* **40** (5), 1217–1260.
- Haylen B. T., de Ridder D., Freeman R. M., et al. (2010) An International Urogynecological Association (IUGA)/ International Continence Society (ICS) joint report on the terminology for female pelvic floor dysfunction. *International Urogynecology Journal* 21 (1), 5–26.
- Health Education England (HEE) (2017) Multi-professional Framework for Advanced Clinical Practice in England. [WWW document.] URL https://advanced-practice. hee.nhs.uk/multi-professional-framework-for-advanced-clinical-practice-in-england/
- Jha S., Moran P., Blackwell A. & Greenham H. (2007) Integrated care pathways: the way forward for continence services? *European Journal of Obstetrics & Gynecology and Reproductive Biology* **134** (1), 120–125.
- LaCross J., Proulx L., Brizzolara K. & Humphrey J. (2021) Effect of rehabilitative ultrasound imaging (RUSI) biofeedback on improving pelvic floor muscle function in individuals with stress urinary incontinence: a systematic review. *Journal of Women's Health Physical Therapy* 45 (4), 174–189.
- Lee L. & DeCara J. M. (2020) Point-of-care ultrasound. Current Cardiology Reports 22 (11): 149. DOI: 10.1007/ s11886-020-01394-y.
- Lone F., Sultan A. H., Stankiewicz A. & Thakar R. (2016) Interobserver agreement of multicompartment ultrasound in the assessment of pelvic floor anatomy. *The British Journal of Radiology* **89** (1059): 20150704. DOI: 10.1259/bjr.20150704.

- LoPresti C. M., Schnobrich D. J., Dversdal R. K. & Schembri F. (2019) A road map for point-of-care ultrasound training in internal medicine residency. *The Ultrasound Journal* **11** (1): 10. DOI: 10.1186/s13089-019-0124-9.
- Mastwyk S., McClelland J., Cooper M. M. & Frawley H. C. (2021) Pelvic floor muscle function in the standing position in women with pelvic floor dysfunction. *International Urogynecology Journal*. DOI: 10.1007/s00192-021-05003-6. [Online ahead of print.]
- National Institute for Health and Care Excellence (NICE) (2021) *Pelvic Floor Dysfunction: Prevention and Non-surgical Management.* [WWW document.] URL https://www.nice.org.uk/guidance/ng210/resources/pelvic-floor-dysfunction-prevention-and-nonsurgical-management-pdf-66143768482501
- Nucifora J., Howard Z. & Weir K. A. (2022) Do patients discharged from the physiotherapy-led pelvic health clinic re-present to the urogynaecology service? *International Urogynecology Journal* **33** (3), 689–695.
- Santoro G. A., Shobeiri S. A., Petros P. P., Zapater P. & Wieczorek A. P. (2016) Perineal body anatomy seen by three-dimensional endovaginal ultrasound of asymptomatic nulliparae. *Colorectal Disease* 18 (4), 400–409.
- Shokoohi H., Duggan N. M., Adhikari S., *et al.* (2020) Point-of-care ultrasound stewardship. *Journal of the American College of Emergency Physicians Open* **1** (6), 1326–1331.
- Skills for Health (SfH) (2019) CI.C.2019 Perform, Interpret and Report on Ultrasound Examinations. [WWW document.] URL https://tools.skillsforhealth.org.uk/competence/show/html/id/4302/
- Smith M., Hayward S. & Innes S. (2022) A proposed framework for point of care lung ultrasound by respiratory physiotherapists: scope of practice, education and governance. *The Ultrasound Journal* 14 (1): 24. DOI: 10.1186/s13089-022-00266-6.
- Smith M., Donnelly G. M., Berry L., Innes S. & Dixon J. (2022) Point of care ultrasound in pelvic health: scope of practice, education and governance for physiotherapists. *International Urogynecology Journal*. DOI: 10.1007/s00192-022-05200-x. [Online ahead of print.]
- Society and College of Radiographers (SCR) & British Medical Ultrasound Society (BMUS) (2019) *Guidelines for Professional Ultrasound Practice*. [WWW document.] URL https://www.sor.org/getmedia/00882406-9321-4b7d-b565-47262c2467de/2020.1.19_scor_bmus_guidelines_-.pdf_2
- Stafford R. E., Coughlin G., Lutton N. J. & Hodges P. W. (2015) Validity of estimation of pelvic floor muscle activity from transperineal ultrasound imaging in men. *PLoS One* **10** (12): e0144342. DOI: 10.1371/journal. pone.0144342.
- Teunissen P. W., Watling C. J., Schrewe B., et al. (2021) Contextual competence: how residents develop competent performance in new settings. Medical Education 55 (9), 1100–1109.
- Whittaker J. L., Ellis R., Hodges P. W., et al. (2019) Imaging with ultrasound in physical therapy: What is the PT's scope of practice? A competency-based educational model and training recommendations. British Journal of Sports Medicine 53 (23), 1447–1453.
- Dr Mike Smith is a senior lecturer at Cardiff University, and provides leadership and

consultancy for a range of physiotherapy, allied health profession and medical specialities on the consolidation and expansion of using PoCUS nationally and internationally. He initiated the CSP becoming a consortium member of CASE, and subsequently led a major review into the CASE accreditation process. Mike sits on a number of British Medical Ultrasound Society committees supporting career imaging and PoCUS in the UK.

Gráinne Donnelly is currently our research reviews co-editor, and will become co-editor of the journal once this edition is published. She is an independent advanced physiotherapy practitioner, and an honorary member of the Perinatal Physical Activity Research Group at Canterbury Christ Church University, Canterbury, UK. Her Open Researcher and Contributor ID is 0000-0002-3437-4196.

Lucia Berry is a senior lecturer in advanced practice (pelvic health) at Brunel University London. She holds the honorary role of advanced physiotherapy practitioner at Guy's and St Thomas' National Health Service (NHS) Foundation Trust, London. Lucia is passionate about training others in the use of PoCUS, which plays a large part in her clinical and academic role in paediatrics, and also pelvic health in adults.

Dr Sue Innes undertook a professional doctorate in healthcare education that looked at the clinical role of musculoskeletal ultrasound imaging for physiotherapists. In her role at the University of Essex, she develops and leads the delivery of the Postgraduate Musculoskeletal Practice and Sonography Pathway.

Jane Dixon is an experienced independent consultant pelvic health physiotherapist. Over the course of her career, she has worked in both the NHS and the private sector. In 2012, Jane was awarded a CSP Fellowship for her services to pelvic health and the profession. Since 2004, she has taught real-time ultrasound scanning of the pelvic floor complex to practitioners who wish to extend their scope of practice. Currently, Jane is a member of the POGP Board of Trustees, and chair of the Education Subcommittee.

This article is reprinted from the International Urogynecology Journal, published by Springer. Some minor amendments have been made in order to make it conform to our house style. Original publication: International Urogynecology Journal (2022). [WWW document.] URL https://doi.org/10.1007/s00192-022-05200-x